

Emergency Unit

PostNet Suite 369, Private Bag X51, Bryanston, 2021

Telephone: 0861 374 7687 / 011 706 4049

Practice number: 0423629

Email: info@erconsulting.co.za

Website: www.erconsulting.co.za

Patient: MR DEWALD POTGIETER
ID: 9005085114080
Gender: M
Cell: 0724186867
DOB: 1990-05-08 (Age: 35)

Main Member: MS LINDA POTGIETER (ERC2063510)
Medical Aid: DISCOVERY SMART PLAN ESSENTIAL ACUTE
MA Number: 154218450 (Dep Nr: 03)
Address: 54 NORFOLK STREET
SHERWOOD
GOEBERHA EASTERN CAPE

Clinical form create time: 2025-05-26 15:34:10

Document no. undefined

Doctor Triage and History

TEWS **Yellow**

Override TEWS set by **Tutyeni-Oletu Nghaamwa**

Presenting Complaint		35-year-old male patient presenting with headaches, nausea, and breathing difficulty over the right arm following an assault
Mobility	Walking	
RR	16	
SBP	170	
DBP	98	
HR	66	
Temp	36.9 °C	
AVPU	Alert	
SPO2	98 %	
Age	35	
History of Presenting Complaint		· Patient reports being assaulted on Saturday morning and is experiencing headaches, nausea, and breathing difficulty over the right arm : The patient also reports a previous nasal issue that has resolved
Past Medical History	Notes	· Patient is a known asthmatic on treatment
Medication History	Notes	· Asthma treatment

Examination

General Examination

Note: · HEENT: · Bruising over the length of the lower eyelid, normal orbital vegeline, and visual intake · No autorrhea or rhinorrhea reported · Central Nervous System: · GCS of 15, no focal neurological deficits · Musculoskeletal: · Complains of lower mandible pain

Focused

Head and Neck	Abnormal	Bruising over the length of the lower eyelid, normal ocular movement , and VA intake
Chest	Abnormal	
Central Nervous System	Normal	GCS of 15, no focal neurological deficits
Musculoskeletal	Abnormal	Complains of lower mandible pain
Skin	Abnormal	Bruising over the length of the lower eyelid ABRASIONS ON THE ELBOWS

Examination Sketches



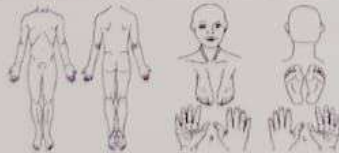

Special Investigations

Radiology - CT - 2025-05-26 16:50:08

Order

Brain Right frontoethmoidal recess opacified. Small mucous retention cyst right maxillary floor. 3 cm left maxillary sinus floor mucus retention cyst with an air-fluid level. Right medial blowout fracture without any entrapment.

Diagnosis

Case Type Major Trauma
Diagnosis Note RIGHT BLOWOUT FRACTURE